Check for updates

REVIEW ARTICLE



Minimal invasiveness in the surgical treatment of intraosseous defects: A systematic review

Anna Simonelli^{1,2} | Mattia Severi^{1,2} | Leonardo Trombelli^{1,2} | Roberto Farina^{1,2}

Correspondence

Anna Simonelli, Research Centre for the Study of Periodontal and Peri-Implant Diseases, University of Ferrara, Corso Giovecca 203, 44121 Ferrara, Italy. Email: anna.simonelli@unife.it

1 | INTRODUCTION

The persistence of deep pockets associated with intraosseous defects following active, nonsurgical therapy (steps I-II of periodontal therapy) represents an indication to surgical treatment. When intraosseous defects are treated with open flap debridement, a significant reduction in probing depth and gain in clinical attachment^{2,3} may be obtained through a reparative process characterized by the formation of a long junctional epithelium, as described in classical studies.^{4,5} As reported by histological and clinical studies, the adjunctive use of regenerative devices (e.g., membranes: enamel matrix derivative; autogenous bone grafts, demineralized freeze-dried bone allograft, natural bone mineral) to open flap debridement may result in a significant qualitative (i.e., amount of regenerated attachment apparatus)⁶⁻¹⁰ and quantitative (i.e., probing parameters)^{3,7-9,11-13} improvement of the outcomes. In this context, in the recent European Federation of Periodontology Clinical Practice Guidelines, the use of regenerative technologies—used either alone or in combination-may be recommended in an attempt to maximize the clinical results, especially when treating defects with unfavorable morphology (ie, one-wall/two-walls components and/or wide defect angle).1

As in other surgical fields, the concept of invasiveness in periodontal regenerative surgery is broad and encompasses several aspects, mainly related to patient perception or objectively assessed by the operator. These include postoperative morbidity (ie, interference of the surgical procedure with daily activities) and discomfort, aesthetic impact, chair time, and costs (for surgery, follow-up visits, and management of complications). While all the aspects listed above may be considered as descriptors of invasiveness, technical elements such as flap design, the extension of the surgical field, the

complexity of the procedure (including the use of regenerative devices and the learning curve), as well as perioperative and postoperative pharmacological and antimicrobial protocols, represent its common determinants.

In the last few decades, technical and technological innovations have been proposed in an attempt to minimize the invasiveness of periodontal regenerative procedures while maintaining or enhancing their regenerative performance. Based on preclinical evidence indicating that flap design has an impact on the quality of wound maturation, 14-16 surgical techniques characterized by a limited flap extension without vertical releasing incisions were proposed to minimize the surgical impact on vascular supply, promote a faster revascularization, and optimize the primary intention healing and wound stability. These techniques, whose distinctive element is the elevation of a single flap to access the defect (ie, the Single Flap Approach 17.18 and Modified Minimally Invasive Surgical Technique 19), were demonstrated to enhance the clinical outcomes of the procedure when compared with traditional techniques based on the elevation of double flaps. 20.21

Also, technological advancements have made new regenerative devices available, the application of which are technically less demanding (as in the case of gels compared with membranes). This contributed to simplification of the surgical procedure (eg, eliminating the need for an additional surgical procedure, as for resorbable membranes and bone substitutes compared with nonresorbable membranes and autogenous bone grafts, respectively) and a reduction of chair time. ^{22,23} Lastly, other perioperative and postoperative pharmacological protocols have been investigated in an effort to favorably modulate the healing phase and reduce the incidence and severity of postoperative complications. In this respect, technologies (eg, low-level laser therapy) have been proposed to improve the

This is an open access article under the terms of the Creative Commons Attribution-NonCommercial-NoDerivs License, which permits use and distribution in any medium, provided the original work is properly cited, the use is non-commercial and no modifications or adaptations are made.

© 2023 The Authors. *Periodontology* 2000 published by John Wiley & Sons Ltd.

 $^{^{1}}$ Research Centre for the Study of Periodontal and Peri-Implant Diseases, University of Ferrara, Ferrara, Italy

²Operative Unit of Dentistry, Azienda Unità Sanitaria Locale (A.U.S.L.) of Ferrara, Ferrara, Italy

biocompatibility of the exposed root surface and enhance wound healing.²⁴⁻²⁶ Also, the use of systemic antibiotic therapies in the postoperative phase has been considered to improve clinical outcomes and prevent postoperative infections.²⁷

Several systematic reviews have evaluated the impact of flap design^{2,28-30} and regenerative technology, ^{3,31,32} as well as perioperative and postoperative protocols,²⁷ on the clinical outcomes of a periodontal regenerative procedure. Differently, the relevance of the same factors on invasiveness (as derived from a systematic review comprehensively considering the pertinent literature) currently remains unknown. The following observations, however, seem to encourage a systematic review specifically addressing this issue: (a) within the context of a periodontal regenerative procedure, the surgical technique used to access the intraosseous defect was shown to reflect on postsurgery pain intensity and dose of analgesics, 21 and promising data on pain, discomfort, and incidence/severity of complications have been reported for new flap designs proposed as minimally invasive in recent prospective studies 19,33; (b) in some controlled trials, the use of resorbable membranes and bone substitutes was associated with similar clinical outcomes compared with nonresorbable membranes and autogenous bone grafts, respectively, thus indicating the possibility of eliminating the need for additional surgeries for membrane removal and autogenous bone harvesting without affecting the reconstructive performance of the procedure 34,35; (c) when compared within a randomized controlled study design, gels containing bioactive agents have shown comparable clinical outcomes compared with more technically demanding devices such as membranes^{36,37}; (d) therapies based on the combination of two or more regenerative devices do not necessarily perform better than monotherapies. 38-40 Also, in some randomized controlled trials, substantial improvements in clinical parameters were obtained following open flap debridement with and without a regenerative technology, thus suggesting that in specific cases the invasiveness of the intervention can be reduced by simplifying or renouncing the application of regenerative devices 41,42; and (e) specific adjunctive perioperative and postoperative protocols have been shown to reduce postoperative pain and limit the increase in gingival recession.²⁶

The present systematic review was performed to summarize the evidence from controlled studies evaluating whether and to what extent specific aspects of the periodontal regenerative procedure (including surgical technique and regenerative technology, as well as perioperative and postoperative adjunctive protocols) may reduce the invasiveness of the latter.

REVIEW

2.1 **Focused questions**

The aim of the present systematic review was to answer the following focused questions: (a) What is the effect of flap design on the invasiveness of regenerative treatment of periodontal intraosseous defects? (b) What is the effect of the regenerative technology on the invasiveness of the surgical treatment of periodontal intraosseous defects? (c) Might specific perioperative or postoperative clinical and/or pharmacological protocols reduce the invasiveness of the regenerative treatment of periodontal intraosseous defects?

2.2 Literature search strategy

An electronic literature search was performed for studies suitable for the present review published up to 30 June 2021.

A primary search was conducted on MEDLINE using the following combination of search terms and Boolean operators: "(intraosseous OR intrabony OR angular OR vertical) AND periodont*". Filters "randomized clinical trial" and "controlled clinical trial" were activated. An additional search was performed on SCOPUS and the bibliography of the most recent and influential systematic reviews on the topic. Only studies written in English were considered.

Article selection

For focused questions 1 and 2, both addressing surgery-related technical aspects, article selection was structured according to the following PICOS system:

- participants (P): adult patients with at least one intraosseous periodontal defect (as detected either clinically and/or radiographically) associated with a periodontal pocket (probing depth > 4 mm) following treatment phase I and II¹;
- intervention (I): access flap (irrespective of flap design and extension) for defect debridement either alone (open flap debridement) or followed by the application of a regenerative device (ie, a membrane device for guided tissue regeneration; enamel matrix derivative; growth factors; preparate from autologous blood; bone grafts/substitutes, or combinations thereof);
- comparison (C): any flap surgery differing from the Intervention for flap design (focused question 1) or number and/or type of regenerative devices (focused question 2);
- outcome measures (O): studies reporting data on at least one of the following descriptors of invasiveness (which were considered as the primary outcome measures of the review) were included: patient-reported outcome measures, intrasurgery and postsurgery complications (as self-reported by the patient or objectively assessed by the operator), oral health-related quality of life, aesthetic impact (as either reported by the patient using questionnaires/scales or objectively assessed in terms of postoperative gingival recession), costs, and chair time. No restrictions in terms of observation period were applied for primary outcomes. Data on secondary outcomes (ie, tooth survival, clinical attachment gain, probing depth reduction) were extracted (if available) only from included studies reporting data on one or more of the primary outcomes. For secondary outcomes, the minimum observation period was 6 months;

6000757, 2023, 1, Downloaded from https://onlinelibrary.wiley.com/doi/10.1111/prd.12467 by CochraneItalia, Wiley Online Library on [01.06/2023]. See the Terms and Condition

of use; OA articles are governed by the applicable Creative Commons I

 studies (S): prospective, parallel-arm,or split-mouth controlled trials (either randomized or not). No restriction was applied in terms of treatment group size.

For focused question 3, article selection was referred to the following PICOS system:

- participants (P): adult patients undergoing regenerative treatment
 of at least one intraosseous periodontal defect (as detected either
 clinically and/or radiographically) associated with a periodontal
 pocket (probing depth > 4 mm) following treatment phase I and II¹;
- intervention (I): specific perioperative and/or postoperative protocol (including drugs, antimicrobials, biostimulation) aimed at reducing the invasiveness of the surgical procedure;
- comparison (C): perioperative and/or postoperative protocol different from the intervention, placebo, or no treatment;
- outcome measures (O): studies reporting data on at least one of the
 following descriptors of invasiveness (which were considered as the
 primary outcome measures of the review) were included: patientreported outcome measures, intrasurgery and postsurgery complications (as self-reported by the patient or objectively assessed by
 the operator), oral health-related quality of life, aesthetic impact
 (as either reported by the patient using questionnaires/scales or
 objectively assessed in terms of postoperative gingival recession),
 costs, and chair time. No restrictions in terms of observation period

- were applied for primary outcomes. Data on secondary outcomes (ie, tooth survival, clinical attachment gain, probing depth reduction) were extracted (if available) only from included studies reporting data on one or more of the primary outcomes. For secondary outcomes, the minimum observation period was 6 months;
- studies (S): prospective, parallel-arm, or split-mouth controlled trials (either randomized or not). No restriction was applied in terms of treatment group size.

2.4 | Search results and descriptions of the included studies

The flowchart of article screening and selection is shown in Figure 1.

Thirteen articles (13 studies) were included (Table 1) and contributed to the review as follows:

- one parallel-arm randomized controlled trial included a comparative evaluation of postoperative pain and analgesic consumption following periodontal regenerative surgery performed according to different flap designs²¹;
- five parallel-arm randomized controlled trials performed a comparative evaluation of periodontal regenerative treatment vs access flap alone in terms of intraoperative and postoperative pain and morbidity, chair time, and/or costs 42-46;

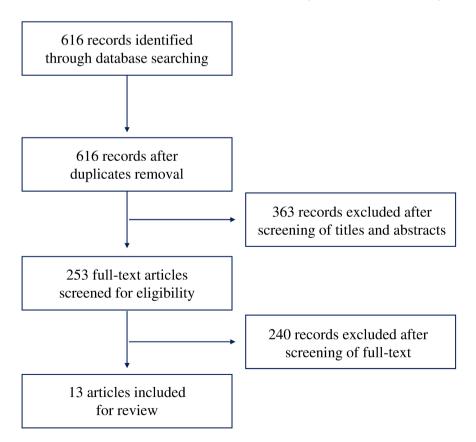

1 article contributing data on access flap designs (Table 2)
11 articles contributing data on regenerative technologies (Tables 3,4)
1 article contributing data on intra- and postoperative protocols (Table 5)

TABLE 1 Characteristics of the studies included in the review

			Periodontology 2000 -WILEY-
Parameters related to the invasiveness of the procedure		Chair time (min) Level of intraoperative pain (VAS) Hardship of the procedure (VAS) procedure (VAS) Duration of postoperative pain (h) Postoperative morbidity Postoperative complications (edema, hematoma, suppuration) Membrane exposure	Chair time (min) Level of intraoperative pain (VAS) Hardship of the procedure (VAS) procedure (VAS) Duration of postoperative pain (h) Number of analgesic tablets Postoperative morbidity Postoperative complications (edema, hematoma, suppuration, presence of granulation tissue, wound dehiscence) Root sensitivity Patient perception of outcomes 1 y after treatment (benefits/ disadvantages) (Continues)
	Regenerative/ reconstructive technology		
	Flap design		
Intervention 3	n° patients (ITT population)		
	Regenerative/ reconstructive technology	none	none
Intervention 2	Flap design	PPT	MPPT/SPPT
	n° patients (ITT population)	57	83
	Regenerative/ reconstructive technology	Resorbable membrane	EMD
	Flap design	FPPT	T4SPT/SPPT
Intervention 1	n° patients (ITT population)	28	88
Study design/ Setting		Parallel-arm RCT/private practice and university	Parallel-arm RCT/private practice and university
First author (year)		(2001)	(2004)

TABLE 1 (Continued)

(1)				e	e é
Parameters related to the invasiveness of the procedure		Chair time (min) Membrane exposure Duration of postoperative pain (d) Postoperative complications (lost suture, hemorrhage, headaches, limited mouth opening) Number of analgesic tablets	Postoperative pain within first 7 d (no/ mild/moderate/ severe) Postoperative complications (bleeding, swelling, wound dehiscence)	Level of postoperative pain (VAS) Duration of postoperative pain (d) Postoperative complications (gingival swelling, gingival color)	Chair time (min) Intraoperative pain Hardship of the procedure Level of postoperative pain (VAS) Postoperative complications (edema, hematoma, wound dehiscence) Number of analgesic tablets
	Regenerative/ reconstructive technology				попе
	Flap r design t				M-MIST
Intervention 3	n° patients (ITT population)				15
	Regenerative/ reconstructive technology	EMD	EMD	EMD	EMD
	Flap design	MPPT/SPPT	MPPT/SPPT	Full-thickness buccal tand lingual flaps	M-MIST
Intervention 2	n° patients (ITT population)	11	35	11	51
	Regenerative/ reconstructive technology	EMD + nonresorbable (e-PTE) membrane	EMD+SBC	EMD+LLLT	EMD+DBBM
_	Flap design	MPPT/SPPT	MPPT/SPPT	Full-thickness buccal and lingual flaps	M-MIST
Intervention 1	n° patients (ITT population)	11	88	11	15
Study design/ Setting		Split-mouth RCT/ university	Parallel-arm RCT/private practice and university	Split-mouth RCT/ university	Parallel-arm RCT/ private practice
First author (year)		Sipos (2005)	Jepsen (2008)	Ozcelik (2008)	Cortellini (2011)

TABLE 1 (Continued)

						Periodontology 2000
Parameters related to the invasiveness of the procedure		Postoperative pain (yes/no) Postoperative complications (gingival swelling, fever, tooth mobility)	 Level of postoperative pain (VAS) Number of analgesic tablets Quality of wound healing 	 Costs (related to either surgery or maintenance over 20 y) Disease recurrence and tooth loss at 20 y 	Perception of oral health (OHRQL-J) at 6, 12, and 24 mo after treatment Tooth mobility	Chair time (min) Postoperative complications (edema, hematoma) Intraoperative pain Hardship of the procedure (VAS) Level of postoperative pain (VAS) Number of analgesic tablets
	Regenerative/ reconstructive technology			none		
	Flap		ı	M	1	1
Intervention 3	n° patients (ITT population)			15		
	Regenerative/ reconstructive technology	β-ТСР	rhPDGF-BB+ β-TCP	e-PTFE membrane	rhFGF-2	none
	Flap design	Full-thickness buccal and palatal/ lingual flaps	МРРТ/ЅРРТ	Buccal and lingual full thickness mucoperiosteal flaps	MPPT/SPPT	Б Б Б
Intervention 2	n° patients (ITT population)	27	14	15	22	15
	Regenerative/ reconstructive technology	rhPDGF-BB+ β-TCP	rhPDGF-BB+ β-TCP	Titanium reinforced e-PTFE membrane	rhFGF-2 + DBBM	ЕМD+DBBМ
	Flap design	Full-thickness buccal and palatal/lingual flaps	SFA	МРРТ	MPPT/SPPT	ЕРР
Intervention 1	n° patients (ITT population)	27	15	15	22 e	15
Study design/ Setting		Parallel-arm RCT/university and hospital	Parallel-arm RCT/ university	Parallel-arm RCT/private practice and university	Parallel-arm RCT/ hospital and private practice	Parallel-arm RCT/ private practice and university
First author (year)		Jayakumar (2011)	Schincaglia (2015)	Cortellini ^a (2017)	Aoki ^b (2020)	Aslan (2020)

TABLE 1 (Continued)

-WILEY-		reriodontology 2000	
Parameters related to the invasiveness of the procedure		Chair time Duration of postoperative pain (d) Level of postoperative pain (VAS) Postoperative complications (swelling severity and duration, spontaneous bleeding, ulceration, dehiscence and/or fenestration)	Patient quality of life (OHIP-14) at 15 d and 12 mo after surgery Number of analgesic tablets Satisfaction with the aesthetic appearance at 12 mo after treatment (VAS) Level of postoperative pain Postoperative complications
	Regenerative/ reconstructive technology	,	
	Flap design		
Intervention 3	n° patients (ITT population)		
	Regenerative/ reconstructive technology	EMD	XBS
	Flap design	Full-thickness mucoperiosteal flap with intrasulcular incisions	CAF or papilla preservation techniques
Intervention 2	n° patients (ITT population)	33	01
	Regenerative/ reconstructive technology	EMD+DBBM	XBS+PDL-MSCs
	Flap design	Full-thickness mucoperiosteal flap with intrasulcular incisions	CAF or papilla preservation techniques
Intervention 1	n° patients (ITT population)	23	00
Study design/ Setting		Parallel-arm RCT/hospital university	Parallet-arm Quasi RCT/ university
First author (year)		Lee (2020)	Sánchez (2020)

Abbreviations: β-TCP, beta-tricalcium phosphate; CAF, coronally advanced flap (Zucchelli and De Sanctis, 2008); DBBM, deproteinized bovine bone mineral; EMD, enamel matrix derivative; e-PTFE, expanded polytetrafluoroethylene; (Ramfjord and Nissle, 1974); OHIP-14, Oral Health Impact Profile; OHRQL-J, Oral Health-Related Quality of Life - Japan; PDL-MSCS, periodontal ligament-derived mesenchymal stem cells; RCT, randomized controlled trial; rhFGF-2, recombinant human fibroblast growth factor-2: rhPDGF-BB, recombinant human platelet-derived growth factor-BB; SBC, synthetic bone graft substitute (mixture of 60% hydroxyapatite and of 40% of beta tricalcium phosphate); EPP, entire papilla preservation³³; ITT, intention to treat; LLLT, low-level laser therapy; M-MIST, modified minimally invasive surgical technique⁴²; MPPT, modified papilla preservation technique⁵⁴; MWF, modified Widman flap SPPT, simplified papilla preservation technique⁵⁵; SFA, single flap approach¹⁷¹⁸; VAS, visual analog scale; XBS, xenogeneic bone substitute. ^a20-y follow-up of a RCT.⁵⁴

(swelling, dentine Quality of wound

hypersensitivity)

healing

^bThis study is the 2-year follow-up of the RCT by Saito et al. (*J Clin Periodontol.* 2019:46, 332-341). Since all the results reported in the study by Saito et al. (2019) have been reported and implemented in the study of Aoki et al. (*J Clin* Periodontol. 2021;48:91-99), only the study of AokY et al. 2021 was considered for the present review.

- seven articles (five parallel-arm randomized controlled trials, one split-mouth randomized controlled trial, one parallel-arm, quasi-randomized controlled trial) performed a comparative evaluation of regenerative periodontal treatment based on combination therapies vs monotherapies in terms of intraoperative and postoperative pain and morbidity, chair time, and/or costs^{39,42,47-51}.
- one article reported the results of a split-mouth randomized controlled trial evaluating the efficacy of intrasurgical and postsurgical low-level laser bio stimulation on postoperative pain and swelling after a periodontal regenerative procedure.²⁶

2.5 Methodology used for data synthesis

Because of differences in experimental design, outcome measure systems, and observation intervals that were found among the included studies, no meta-analysis could be performed. Therefore, data were summarized according to a narrative style.

2.6 Assessment of risk of bias in the included studies

For randomized controlled trials, the methodological quality assessment was performed using version 2 of the Cochrane tool for assessing the risk of bias in randomized trials.⁵² Five main domains for risk of bias were assessed: randomization process, deviations from the intended interventions, missing outcomes data. measurement of the outcomes, and selection of the reported results. When assigning the risk of bias related to the domain "measurement of the outcomes", the assessment was referred to the primary outcomes of the review. A risk of bias judgment (among "low risk of bias", "some concerns", or "high risk of bias") was assigned to each domain (depending on the descriptions given for each field) and to the entire study.

For the included guasi-randomized controlled trial study, a methodological quality assessment was performed according to the Risk of Bias in Nonrandomized Studies of Interventions.⁵³ Seven main domains for risk of bias were assessed: bias because of confounding, bias in selection of participants into the study, bias in classification of interventions, bias resulting from deviations from intended interventions, bias because of missing data, bias in the measurement of outcomes, and bias in selection of the reported result. Bias in measurement of the outcomes was judged in relation to the primary outcomes of the review. A risk of bias judgment (among "low risk of bias," "moderate risk of bias," "serious risk of bias," "critical risk of bias," or "no information") was assigned to each domain (depending on the descriptions given for each field) and to the entire study.

Synthesis of the main findings

2.7.1 What is the effect of flap design on the invasiveness of the surgical regenerative treatment of intraosseous defects?

One study²¹ contributed this section. The main study characteristics and findings are reported in Table 2. Twenty-nine intraosseous

TABLE 2 Main findings of the only controlled study (parallel-arm randomized controlled trial) evaluating the effect of flap design on the invasiveness of a periodontal regenerative procedure in the treatment of intraosseous defects

First author (year)	Flap design/ regenerative technology	Intervention 2 Flap design/ regenerative technology	Postoperative pain and number of analgesic tablets	Postoperative morbidity and complications
Schincaglia et al (2015)	SFA/rhPDGF-BB+ β-TCP	DFA/rhPDGF-BB+ β-TCP	Postoperative pain At day 1, 2, and 6 postsurgery, a significantly greater level of postoperative pain was self-reported after Intervention 2 compared with Intervention 1 Number of analgesics Total dose of analgesics assumed during the first 2 postoperative wk after Intervention 1 and 2: Intervention 1: 2.73±5.04 Intervention 2: 8.69±11.6 At day 1 postsurgery, a significantly greater number of analgesics was used after Intervention 2 compared with Intervention 1 (3.2±2.9 vs 1.1±2.2, respectively)	Intervention 1: 12 and 8 sites showed complete flap closure (EHI = 1, 2, 3) and optimal wound healing (EHI = 1), respectively Intervention 2: 6 and 3 sites showed complete flap closure (EHI = 1, 2, 3) and optimal wound healing (EHI = 1), respectively

Abbreviations: β-TCP, beta-tricalcium phosphate; DFA, Double Flap Approach performed according Modified Papilla Preservation Technique⁵⁴ or Simplified Papilla Preservation Technique⁵⁵; EHI, Early Healing Index⁵⁶; rhPDGF-BB, recombinant human platelet-derived growth factor-BB; SFA, Single Flap Approach. 17,18

defects with a varying number of residual bony walls (ranging from mainly one to mainly three) were randomly assigned to surgical access according to the Single Flap Approach^{17,18} (Figure 2) or the Double Flap Approach^{54,55} (Figure 3). While the single flap approach consisted of a single mucoperiosteal flap elevated on the vestibular or lingual/palatal side (depending on defect extension), leaving the supracrestal interproximal soft tissues undetached, the Double Flap Approach was characterized by the elevation of full thickness flaps on both buccal and lingual/palatal aspects according to papilla preservation techniques. 54,55 Both treatments with Single Flap Approach and Double Flap Approach showed similar mesio-distal extension of the flap, with no differences in the number of teeth/papillae included in the surgical area. Moreover, no vertical releasing incisions were performed in either the Single Flap Approach or Double Flap Approach groups. Irrespective of treatment allocation, all defects received recombinant human platelet-derived growth factor-BB plus beta-tricalcium phosphate at the completion of defect degranulation and root debridement.

Lower postoperative pain (as evaluated on a 100-mm visual analog scale) was experienced throughout the whole

postsurgical period (from day 1 to day 14 after surgery) after the Single Flap Approach compared with the Double Flap Approach, with the intergroup difference reaching statistical significance at the early observation intervals (day 1 at 08:00 a.m., 01:00 p.m., and 08:00 p.m.; day 2 at 01:00 p.m. and 08:00 p.m.) and on the sixth day after surgery. A significantly higher dose of self-administered rescue analgesic (ie, 600-mg ibuprofen tablets) was registered on day 1 after treatment in the Single Flap Approach group compared with the Double Flap Approach group (1.1 ± 2.2) and 3.2 ± 2.9 , respectively; P = .019). The mean dose of analgesic taken within the first 2 postoperative weeks was 2.73 ± 5.04 and 8.69 ± 11.6 in the Single and Double Flap Approach groups, respectively, with the difference not reaching statistical significance. These results were ascribed, at least in part, to the better quality of early wound healing at the incision margin, as observed in the Single Flap Approach group at 2 weeks following surgery. In particular, 53% of sites accessed according to the Single Flap Approach showed optimal wound closure (ie, Early Healing Index $^{56} = 1$), while only 23% of sites in the Double Flap Approach group showed the same quality of healing.

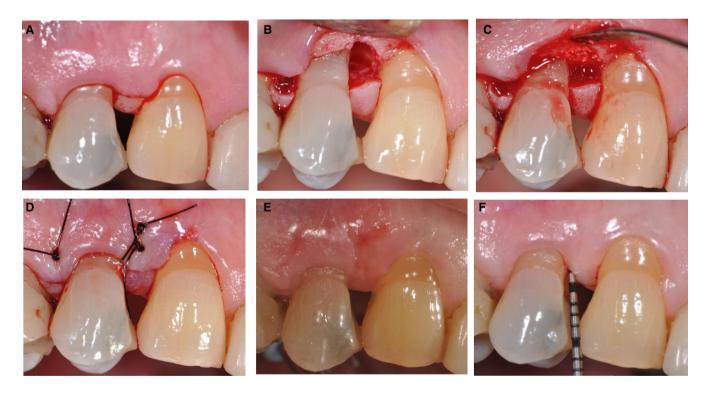

FIGURE 2 Treatment of a periodontal intraosseous defect with a buccal Single Flap Approach (Trombelli et al^{17,18}) and rh-PDGF-BB plus β-TCP. A, A buccal envelope flap without vertical releasing incisions is elevated. Sulcular incisions are made following the gingival margin of the teeth included in the surgical area. The mesio-distal extension of the flap is kept limited while ensuring access for defect debridement. An oblique or horizontal, butt-joint incision is made at the buccal aspect of the interdental papilla overlying the intraosseous defect. An adequate amount of supracrestal soft tissue remains connected to the undetached papilla to ensure subsequent flap adaptation and suturing. B, A microsurgical periosteal elevator is used to raise a flap only on one side (buccal or oral), leaving the other portion of the interdental supracrestal soft tissues undetached. C, The intraosseous component of the defect is filled with β -TCP mixed with rh-PDGF-BB. D, For wound closure, a horizontal internal mattress suture is placed between the flap and the base of the attached papilla to ensure repositioning of flap. A second internal mattress suture (vertical or horizontal) is placed between the most coronal portion of the flap and the most coronal portion of the papilla as needed. E, Clinical aspect at suture removal (2 wk postsurgery). F, At 6 mo postsurgery, pocket probing depth amounts to 4mm (reprinted from Schincaglia et al²¹). β-TCP, beta-tricalcium phosphate; rh-PDGF-BB, recombinant human plateletderived growth factor-BB

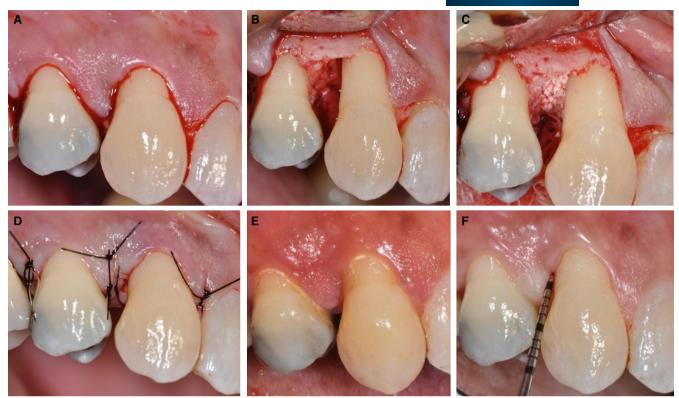

FIGURE 3 Treatment of a periodontal intraosseous defect with a Double Flap Approach (SPPF; Cortellini et al⁵⁵) and rh-PDGF-BB plus β-TCP. A, An envelope flap without vertical releasing incisions is elevated on either the buccal or palatal aspect. Sulcular incisions are made following the gingival margin of the teeth included in the surgical area. The mesio-distal extension of the flap is kept limited while ensuring access for defect debridement. An incision is made at the buccal aspect of the interdental papilla overlying the intraosseous defect according to the SPPF. 55 B, A microsurgical periosteal elevator is used to raise a flap on both buccal and palatal sides. C, The intraosseous component of the defect is filled with β -TCP mixed with rh-PDGF-BB. D, Primary closure is achieved according to the suturing technique of the SPPF.⁵⁵ First, a horizontal, "offset" internal mattress suture is placed in the defect-associated interdental space. The interdental tissue above the defect is then closed with two interrupted sutures. E, Clinical aspect at suture removal (2 wk postsurgery). F, At 6 mo postsurgery, pocket probing depth amounts to 3 mm (reprinted from Schincaglia et al 21). β -TCP, beta-tricalcium phosphate; rh-PDG-BB, recombinant human platelet-derived growth factor-BB; SPPF, simplified papilla preservation flap

Secondary outcomes

Both the Single Flap Approach and the Double Flap Approach resulted in a minimal increase in interproximal gingival recession (0.1 ± 0.7 and 0.4 ± 1.3 , respectively), without a significant intergroup difference. Moreover, when combined with recombinant human platelet-derived growth factor-BB plus beta-tricalcium phosphate, the single flap approach resulted in greater, although not significantly, clinical attachment gain and probing depth reduction than the double flap approach. Mean 6-month clinical attachment gain and probing depth reductions were 4.0 and 4.1 mm, respectively, in the single flap approach group, and 3.2 and 3.6 mm, respectively, in the double flap approach group.

2.7.2 What is the effect of the regenerative technology on the invasiveness of the regenerative treatment of intraosseous defects?

2.7.2.1 | Periodontal regenerative treatment vs open flap debridement

The list of studies contributing this section as well as their main characteristics and findings are reported in Table 3.

All studies incorporated an evaluation of the effect of a regenerative technology on the invasiveness of open flap debridement in the treatment of an intraosseous defect. The following regenerative/reconstructive technologies were considered: guided tissue regeneration with resorbable⁴³ or nonresorbable⁴⁵ membranes, enamel matrix derivative alone 42,44 or in combination with deproteinized bovine bone mineral. 42,46 Invasiveness was evaluated in terms of postoperative pain, morbidity, postoperative complications, surgery-related chair time, and costs, as well as patient perception of the outcomes at 1 year following treatment administration. All studies included an evaluation of the clinical outcomes of the investigated procedures, while only one study reported radiographic outcomes.42

Questionnaires and the visual analog scale were used to evaluate the self-reported levels of pain perceived during either the surgical procedure 42-44 or the early healing phase. 42-44,46

Intraoperative pain

For intraoperative pain levels, no significant effect of the adjunctive use of a resorbable membrane was reported in the study by Cortellini et al⁴³—where pain was assessed on a 100-mm visual

following Intervention 1:53.3%

7.3% and 5.4% after Intervention 1 and 2,

hematoma was

the prevalence of postoperative

observed after either

Suppuration was never Intervention 1 or 2

respectively

Incidence of membrane

exposure at 3 wk

	Other parameters	
	Costs	ē
	Surgery-related chair time	Intervention 1 was significantly longer than Intervention 2 (98.7 ± 45.7 min vs 74.9 ± 33.6, respectively)
	Postoperative morbidity and complications	Postoperative morbidity 35.7% and 32.1% of patients reported interference with daily activities after Intervention 1 and 2, respectively, with no significant difference in the duration of the interference (Intervention 1:2.7±2.3 d; Intervention 2:2.4±1.3 d) Postoperative complications During the 1st week after surgery, postoperative edema was significantly more prevalent after Intervention 1
	Postoperative pain and dose of analgesics	Postoperative pain No significant difference in the prevalence of subjects experiencing postoperative pain after Intervention 1 and 2 was reported Postoperative pain level after Intervention 1 and 2 was 28.1±20 and 26.4±17.6 VAS units, respectively No significant difference in pain duration between Intervention 1 and 2 (14.1±15.6 vs 24.7±39.1 h, respectively) was reported
	Flap design used Intraoperative pain and to perform OFD hardship of the procedure	10.4% and 28.6% of patients reported moderate pain following Intervention 1 and 2, respectively, with no significant difference in pain intensity (Intervention 1: 14±14 VAS units; Intervention 2: 21±15 VAS units) Hardship of the procedure between in the hardship of the procedure between Intervention 1 (VAS units 24±25) and Intervention 2 (VAS units 24±25) and Intervention 2 (VAS units 24±25) and Intervention 2 (VAS units 22±23) was reported
Intervention 2	Flap design used to perform OFD	Tdds
Intervention 1	Flap design and regenerative technology	SPPT + resorbable membrane
	First author (year)	Cortellini (2001)

	Intervention 1	Intervention 2						
First author (year)	Flap design and regenerative technology	Flap design used to perform OFD	Intraoperative pain and hardship of the procedure	Postoperative pain and dose of analgesics	Postoperative morbidity and complications	Surgery-related chair time	Costs	Other parameters
(2004)	MPPT/SPPT + EMD	MPPT/SPPT	Intraoperative pain 35% and 27% of patients reported moderate intraoperative pain after Intervention 1 and 2, respectively, with no significant difference in pain intensity (Intervention 1: 20.5±15.7 VAS units; Intervention 2: 18.4±15.6 VAS units) Hardship of the procedure No significant differences in the hardship of the procedure was reported for Intervention 1 (28±25 VAS units) and Intervention 2 (23±24 VAS units)	Postoperative pain No significant difference in the prevalence of patients reporting postoperative pain after Intervention 1 or 2 (50% vs 58%, respectively) was observed No significant difference in pain level was reported after Intervention 1 and 2 (VAS units: 28 ± 20 vs 31 ± 23, respectively) No significant difference in pain duration was reported after Intervention 1 and 2 (31 ± 58 vs 27 ± 31h, respectively) Number of andgesics No significant difference in the number of analgesics was reported after Intervention 1 (4.3 ± 4.5) and Intervention 2 (5.3 ± 5.2)	Postoperative morbidity 29.5% and 23.8% of patients reported interferences with daily activities after Intervention 1 and 2, respectively Interference with daily activity: Intervention 1: 3.6 ± 2.5 d, Intervention 2: 3.2 ± 2.1 d Postoperative complications No significant differences were observed after Intervention 1 and 2 in terms of: • postoperative edema hematoma • wound dehiscence (complicated healing was observed in 21.7% and 19.2% of subjects treated with Intervention 1 and 2, respectively) • root sensitivity • suppuration (never observed)	Although not significantly, Intervention 1 was longer than Intervention 2 (80±34 vs 76±36 min, respectively)		Patient perception of the outcomes 1 y after treatment No significant differences in terms of patient perception of the outcomes at 1 y after Intervention 1 and 2 were reported
(2011)	M-MIST+EMD	M-MIST	Intraoperative pain No intraoperative pain was reported by patients undergoing either Intervention 1 or Intervention 2 Hardship of the procedure None of the treated patients reported personal feeling of hardship of the procedure	Postoperative pain Discomfort was reported by 2 patients treated with Intervention 1 (VAS units 11.5±0.7) and by 3 patients treated with Intervention 2 (VAS units 10.7±2.1) Number of analgesics After Intervention 1, 4 patients needed rescue analgesics (average number of tablets: 0.3±0.6). After Intervention 2, 3 patients needed analgesics (average number of tablets: 0.4±0.7)	Postoperative complications No edema and hematoma were noted after both Intervention1 and 2 During the first 6 wk after surgery, primary intention closure was maintained in all treated sites	Intervention 1: 54.2±7.4 min; Intervention 2: 52.9±5.6 min		

TABLE 3 (Continued)

Intervention 2 and 1 experienced recurrences, respectively

costs partly offset by lower need and cost for

15 and 11

retreatment) Mean cumulative costs for Intervention 1:

159.00±88.95 € (buccal and lingual

mucoperiosteal flaps plus nonresorbable

membrane) or 99.79 ± 54.14 € (MPPT plus membrane)

nonresorbable

(pan
ontinu
<u>Ŭ</u>
E 3
BL
Δ

32	Lv	VILEY	– Periodontology 2000	
		Other parameters		Lost teeth Over 20y, two teeth were lost after Intervention 2. No teeth were lost after Intervention 1 Disease recurrence Over 20y, patients undergoing
		Costs		Average estimated costs cost teeth of interventions over 20,, were higher for teeth Intervention 1 (1183€) compared Intervention 2 2. No (549€) were Intervention Disease refor Intervention Disease reformation Disease
		Surgery-related chair time	Intervention 1: 58.9±6.2 min; Intervention 2: 52.9±5.6 min	
		Postoperative morbidity and complications	Postoperative complications No edema or hematoma were observed after both Intervention1 and 2 During the first 6 wk after surgery, primary intention closure was maintained at all sites except one treated with Intervention 1	
		Postoperative pain and dose of analgesics	Postoperative pain Discomfort was reported by 4 patients treated with Intervention 1 (12.3 ± 3.1 VAS units) and by 3 patients treated with Intervention 2 (10.7 ± 0.7 VAS units) Number of analgesics After Intervention 1 and Intervention 2, 4 and 3 patients, respectively, needed rescue analgesics The average number of tablets used was 0.5 ± 1 after Intervention 1 and 0.4 ± 0.7 after Intervention 2	
		Intraoperative pain and hardship of the procedure	Intraoperative pain was reported by patients treated with either Intervention 1 or Intervention 2 Hardship of the procedure None of the treated patients reported personal feeling of hardship of the procedure	
	Intervention 2	Flap design used to perform OFD	M-MIST	HWW H
(Continued)	Intervention 1	Flap design and regenerative technology	M-MIST + EMD + DBBM	MPPT/buccal and lingual mucoperiosteal flaps + nonresorbable (e-PTFE) membrane
TABLE 3 (Continued)		First author (year)	Cortellini (2011)	Cortellini (2017)

(6000757, 2023, 1, Downloaded from https://onlinelibrary.wiley.com/doi/10.1111/prd.12467 by Cochranelfalia, Wiley Online Library on [01.06/2023]. See the Terms and Conditions

	Intervention 1	Intervention 2						
First author (year)	Flap design and First author regenerative (year) technology	Flap design used to perform OFD	Flap design used Intraoperative pain and to perform OFD hardship of the procedure	Postoperative pain and dose of analgesics	Postoperative morbidity and complications	Surgery-related chair time	Costs	Other parameters
Aslan et al. (2020)	EPP+EMD+DBBM	БР	Intraoperative pain No intraoperative pain was reported by patients undergoing either Intervention 1 or Intervention 2 Hardship of the procedure None of the treated patients reported personal feeling of hardship of the surgical procedure at the end of the intervention	Postoperative pain No significant difference was observed between Intervention 1 and Intervention 2 in terms of postoperative discomfort. Slight discomfort was reported by 2 patients treated with Intervention 1 (9.33 ± 9.03 VAS units) and by 1 patient treated with Intervention 2 (8.33 ± 9.03 VAS units) Number of analgasics No significant difference in the number of analgasics was reported after Intervention 1 (0.87 ± 0.74) and Intervention 2 (0.73 ± 0.88)	Postoperative complications No edema or hematoma were observed after both Intervention1 and Intervention 2	Intervention 1 was significantly longer than Intervention 2 (65.4±10.94 vs 55.07±7.86 min, respectively)		

e-PTFE, expanded povine bone mineral; EMD, enamel matrix derivative (Emdogain); e-PTFE, expanded polytetrafluoroethylene; EPP, entire papilla preservation³³; M-MIST, modified minimally invasive surgical technique⁴²; MPPT, modified papilla preservation technique⁵⁴; WWF, modified Widman flap (Ramfjord and Nissle, 1974); OFD, open flap debridement; SPPT, simplified papilla preservation technique⁵⁵; VAS, visual analog scale.

Periodontology 2000 analog scale (guided tissue regeneration: 14 ± 14; open flap debridement: 21 ± 15 ; P=.305)—despite a significantly higher number of periosteal incisions being needed in the guided tissue regeneration group to achieve primary intention closure. Similarly, no effect on intraoperative pain was observed for the additional use of a biologic agent with or without a scaffold biomaterial in the other studies. 42,46 Absence of pain was reported by all patients treated with enamel matrix derivative, enamel matrix derivative plus deproteinized bovine bone mineral, and open flap debridement in the study by Cortellini and Tonetti, 42 or with enamel matrix derivative plus deproteinized bovine bone mineral, and open flap debridement in the study by Aslan et al. 46 In the study by Tonetti et al, 44 moderate intraoperative pain was recorded in 35% of patients treated with enamel matrix derivative and 27% of patients treated with open flap debridement, with no significant intergroup differences. Postoperative pain and morbidity Irrespective of the regenerative strategy (ie, guided tissue regeneration with resorbable membrane, enamel matrix derivative alone or with deproteinized bovine bone mineral), no significant difference in visual analog scale scores related to postoperative pain were reported by patients treated with a regenerative procedure or open flap debridement. In the study by Cortellini et al. 43 more than 50% of patients treated with either resorbable membrane

(https://onlinelibrary.wiley.com/terms-and-conditions) on Wiley Online Library for rules of use; OA articles are governed by the applicable Creative Commons License

matrix derivative+deproteinized bovine bone mineral: 13.3%; open flap debridement: 6.7%) or postoperative pain intensity, as assessed on a visual analog scale during the first post operative week (enamel matrix derivative+deproteinized bovine bone mineral: 9.33 ± 9.03 ; open flap debridement: 8.33 ± 9.38) in the study by Aslan et al.⁴⁶

No significant differences in the dose of analgesics were reported after regenerative treatment with enamel matrix derivative alone or in combination with deproteinized bovine bone mineral compared with open flap debridement. The mean number of analgesics used during the first week following treatment with enamel matrix derivative and open flap debridement was 4.3 ± 4.5 and 5.3 ± 5.2 , respectively, in the study by Tonetti et al, ⁴⁴ and 0.3 ± 0.6 and 0.4 ± 0.7 , respectively, in the study by Cortellini and Tonetti. ⁴² For studies including a comparative evaluation of enamel matrix derivative plus deproteinized bovine bone mineral and open flap debridement, the dose was 0.5 ± 1 and 0.4 ± 0.7 , respectively, in the study by Cortellini and Tonetti, ⁴² and 0.87 ± 0.74 and 0.73 ± 0.88 , respectively, in the study by Aslan et al. ⁴⁶

Studies consistently indicated that the adjunctive use of a regenerative technology does not interfere significantly on the impact of the intervention on daily activities. In the study by Cortellini et al, 43 35.7% of patients treated with resorbable membranes and 32.1% of patients treated with open flap debridement reported that the surgical procedure interfered with daily activity for an average of 2.7 ± 2.3 and $2.4\pm1.3\,\text{days}$, respectively, without significant intergroup differences. In the study by Tonetti et al, 44 interference with daily activities was reported after surgery by 29.5% and 23.8% of patients treated with enamel matrix derivative and open flap debridement, respectively. The duration of the effect (mean number of days) was similar between groups (enamel matrix derivative: 3.6 ± 2.5 ; open flap debridement: 3.2 ± 2.1).

Postoperative complications and surgery-related chair time

The impact of regenerative devices on postoperative complications (including edema, hematoma, suppuration, wound dehiscence, and root sensitivity) was assessed through questionnaires.

In the study by Cortellini et al,⁴³ the use of a resorbable membrane was associated with a significantly greater prevalence of postoperative edema compared with open flap debridement at 1-week postsurgery, while a small hematoma was observed in a minority of patients in both groups (guided tissue regeneration: 5.4%; open flap debridement: 7.3%). Suppuration never occurred. 43 Differently, the additional use of enamel matrix derivative with or without deproteinized bovine bone mineral did not have a significant impact on postoperative complications. In the study by Tonetti et al, 44 a similar frequency of postsurgical edema, hematoma, and wound dehiscence was observed after open flap debridement with/without enamel matrix derivative application. In all treated cases, the prevalence of postsurgical complications was higher during the first week after surgery and rapidly decreased thereafter. Moreover, root sensitivity occurred in 45% and 35% of patients treated with enamel matrix derivative and open flap debridement, respectively, and no significant

intergroup differences were observed. In both groups, a greater prevalence of root sensitivity occurred 3 weeks after treatment and decreased over the following weeks. Similar results were reported by other Authors, who reported no edema or hematoma and a low prevalence of wound dehiscence after treatment with enamel matrix derivative plus deproteinized bovine bone mineral, enamel matrix derivative alone, and open flap debridement, or enamel matrix derivative plus deproteinized bovine bone mineral and open flap debridement.

The magnitude of the increase in surgery-related chair time because of the adjunctive use of regenerative devices was dependent on the type and number of devices. The adjunctive use of enamel matrix derivative was associated with a slight, nonsignificant increase in chair time: the duration of the surgical procedure for the enamel matrix derivative and open flap debridement treatments was $80 \pm 34 \text{ vs } 76 \pm 36 \text{ minutes}$, respectively, in the study by Tonetti et al⁴⁴ and $54.2 \pm 7.4 \text{ vs}$ $52.9 \pm 5.6 \text{ minutes}$, respectively, in the study by Cortellini and Tonetti.⁴² A significantly longer chair time compared with open flap debridement was recorded when enamel matrix derivative and deproteinized bovine bone mineral were combined $(52.9 \pm 5.6 \text{ vs } 58.9 \pm 6.2 \text{ minutes}, \text{ respectively})$, as reported in the study by Cortellini and Tonetti. 42 Consistently, Aslan et al. 46 reported a chair time of 55.07 ± 7.86 and 65.4 ± 10.94 minutes for open flap debridement and enamel matrix derivative plus deproteinized bovine bone mineral, respectively, the intergroup difference being statistically significant. A statistically significant and clinically relevant impact of the regenerative technology on chair time was also demonstrated for guided tissue regeneration: additional 24 minutes were needed on average to place a resorbable membrane during open flap debridement.43

Surgery-related costs and aesthetic impairment

Surgery-related costs were evaluated in a study population randomly assigned to receive guided tissue regeneration or open flap debridement and monitored over an observation period of 20 years. The higher costs paid for regenerative treatment were compensated over time by higher tooth retention and less need for surgical reintervention/tooth replacement in the guided tissue regeneration group. Although clearly recognizing the benefits of surgical treatment in terms of "improvement of gingival health" and "tooth preservation", however, patients may consider the additional costs of the regenerative technology a disadvantage. 44

Secondary outcomes

In the studies included in the present review, open flap debridement determined improvements in clinical outcomes (consisting in significant clinical attachment gain and probing depth reduction) compared with baseline when performed either alone or in combination with regenerative devices. The significance of the adjunctive effect of regenerative devices differed among studies. When compared with open flap debridement, the additional use of a resorbable membrane resulted in significantly higher clinical attachment gain $(3.5\pm2.1 \text{vs}\ 2.6\pm1.8 \text{mm})$ and a lower prevalence of residual sites

with a probing depth of 6 mm or higher (5.5% vs 18.5%) in the study by Cortellini et al.⁴³ The additional use of enamel matrix derivative resulted in significantly higher clinical attachment gain $(3.1 \pm 1.5 \text{ vs})$ 2.5 ± 1.5 mm) and probing depth reduction $(3.9 \pm 1.7 \text{ vs } 3.3 \pm 1.7 \text{ mm})$ in the study by Tonetti et al,⁵⁷ but not in the study by Cortellini and Tonetti.⁴² Two studies consistently reported similar clinical attachment gain and probing depth reduction for the association between enamel matrix derivative plus deproteinized bovine bone mineral and open flap debridement. 42,46

2.7.2.2 | Periodontal regenerative treatment based on monotherapies vs combined therapies

Table 4 summarizes the evidence on the invasiveness of periodontal regenerative treatment performed using monotherapies or combined therapies. Comparisons included enamel matrix derivative with/without nonresorbable membrane, 39 enamel matrix derivative with/without graft material, 42,47 recombinant human fibroblast growth factor-2 with/without deproteinized bovine bone mineral, 51 deproteinized bovine bone mineral with/without enamel matrix derivative, 49 collagenated deproteinized bovine bone mineral with/ without autologous periodontal ligament-derived mesenchymal stem cells, 50 and beta-tricalcium phosphate with/without recombinant human platelet-derived growth factor-BB.48

Postoperative pain and analgesic consumption

High heterogeneity in postoperative pain and discomfort was observed among studies comparing monotherapies and combined therapies. In four studies, regenerative treatment with either mono or combined technologies resulted in a similar perception of postoperative pain, as reported by patients 1 week after surgery. 42,47,48,50 In this respect, two studies 42,47 reported a similar prevalence and intensity of postoperative pain when enamel matrix derivative alone or in association with a scaffold biomaterial was used as a regenerative technology. In the study by Jepsen et al. 47 a similar prevalence of patients treated with enamel matrix derivative or enamel matrix derivative plus synthetic bone substitute reported an absence of pain (41.7% and 43.6%, respectively), as well as mild, moderate, and severe pain. Likewise, patients treated with enamel matrix derivative or enamel matrix derivative plus deproteinized bovine bone mineral reported a similar, slight discomfort (enamel matrix derivative: 11.5 ± 0.7, enamel matrix derivative + deproteinized bovine bone mineral: 12.3 ± 3.1 , as assessed with a visual analog scale score 1 week after surgery) in the study by Cortellini and Tonetti.⁴² A similar prevalence of pain, without significant intergroup differences, was also reported when beta-tricalcium phosphate was used alone or in combination with recombinant human platelet-derived growth factor-BB⁴⁸ and a similar level of mild/moderate pain was reported when collagenated deproteinized bovine bone mineral was used with/without periodontal ligament-derived mesenchymal stem cells. ⁵⁰ By contrast, other studies reported a different postoperative course in terms of pain intensity among patients treated with mono vs combined therapies. While in the study by Sipos et al³⁹ the additional use of a membrane resulted in higher postoperative pain in

patients treated with enamel matrix derivative, thus favoring enamel matrix derivative-based monotherapy, in the study by Lee et al,49 the combination of enamel matrix derivative with deproteinized bovine bone mineral was associated with lower postoperative pain values compared with deproteinized bovine bone mineral alone, thus suggesting that the additional use of enamel matrix derivative may favorably modulate the tolerability of deproteinized bovine bone mineral monotherapy.

No significant differences in the dose of analgesics were reported after regenerative treatment performed with mono or combined technologies. In the study by Sánchez et al,50 the dose of analgesics was not dependent on the adjunctive use of periodontal ligament-derived mesenchymal stem cells in patients treated with collagenated deproteinized bovine bone mineral. Similarly, no difference in the use of analgesics was observed by Cortellini and Tonetti⁴² between patients receiving enamel matrix derivative alone or combined with deproteinized bovine bone mineral. Two patients treated with enamel matrix derivative and four patients treated with enamel matrix derivative plus deproteinized bovine bone mineral used analgesics, and the mean dose was similar between the groups (enamel matrix derivative group: 0.3 ± 0.6 pills; enamel matrix derivative + deproteinized bovine bone mineral group: 0.5 ± 1 pills).

Postoperative complications and surgery-related chair time

A high consistency was observed among studies comparing mono and combined therapies in terms of postoperative complications. The regenerative treatments compared in terms of postoperative complications were enamel matrix derivative with or without graft material (synthetic bone substitute), 47 graft material (deproteinized bovine bone mineral) with or without enamel matrix derivative. 49 and collagenated deproteinized bovine bone mineral with/without periodontal ligament-derived mesenchymal stem cells. 50 Among studies, similar findings were reported for the quality of postoperative wound healing (ie, wound closure at the defect-associated interdental papilla) as evaluated through the Early Healing Index⁵⁶ or dichotomous assessment (ie, the presence/absence of dehiscence and fenestrations). 47,49,50 In the study by Jepsen et al. 47 no differences in Early Healing Index were detected after treatment with enamel matrix derivative or enamel matrix derivative plus deproteinized bovine bone mineral at 1 and 2 weeks after surgery. Sánchez et al⁵⁰ reported similar values of Early Healing Index at 1, 2, 4, and 12 weeks after treatment with collagenated deproteinized bovine bone mineral with or without periodontal ligament-derived mesenchymal stem cells, with no significant intergroup differences at any of the observation intervals. Moreover, an absence of dehiscence or fenestrations was observed with a similar prevalence in patients receiving deproteinized bovine bone mineral alone (81.8%) or deproteinized bovine bone mineral plus enamel matrix derivative (95%) 2 weeks after surgery in the study by Lee et al. 49 Consistent with observations on the Early Healing Index, the type of therapy (mono or combined) did not show an influence on postoperative edema, swelling, hematoma, dentine hypersensitivity, and spontaneous bleeding. 39,42,47-50

		Additional parameters		
		Chair time	Intervention 2 was longer than Intervention 1 (73.3 ± 29.0 vs 64.8 ± 26.6 min, respectively)	
		Postoperative complications	6 wk after Intervention 2, 8 sites showed minor membrane exposure (1-2 mm) and 2 sites showed advanced exposure (>3 mm) Additional number of days with postoperative discomfort (mean 0.2 d, range 0-1.0 d) were recorded after membrane removal in Intervention 2	Postoperative complications Intervention 1 and 2 resulted in: • similar prevalence of patients reporting a complete absence of postsurgical bleeding (80.6% after Intervention 1 and 79.5% after Intervention 2): • similar prevalence of patients reporting no swelling (33.3% and 30.8% after Intervention 1 and 2, respectively); • similar prevalence of sites showing optimal wound healing (EHI = 1) at 7 and 14d after surgery
		Postoperative pain and number of analgesic tablets	Postoperative pain duration was significantly lower after Intervention 1 compared with Intervention 2 (1.4 ± 1.4 vs 3.5 ± 2.2 d, respectively)	Absence of postoperative pain was reported by the 41.7% of patients treated with Intervention 1 and 43.6% of patients treated with Intervention 2
		Intraoperative pain and hardship of the procedure		
Intervention 2	(combination therapy)	Flap design and regenerative technology	MPPT/SPPT + EMD + nonresorbable (e-PTFE) membrane	MPPT/SPPT + EMD + SBC
Intervention 1	(monotherapy)	Flap design and regenerative technology	MPPT/SPPT+EMD	MPPT/SPPT+EMD
		First author (year)	Sipos (2005)	Jepsen (2008)

TABLE 4 (Continued)

			3,
Additional parameters			Evaluation of the oral health related quality of life No significant changes in the mean total OHRQL-J scores were recorded at 6, 12, and 24mo after Intervention 1 and Intervention 2
Chair time	Intervention 1: 54.2±7.4 min; Intervention 2: 58.9±6.2 min		
Postoperative complications	Postoperative complications No edema or hematoma were observed after each Intervention During the first 6 wk after surgery, primary intention closure was maintained at all sites (except from 1 sites in Intervention 2 group who showed discontinuity of the interdental wound)	Postoperative complications No significant differences in swelling, tooth mobility and fever were reported by patients receiving either Intervention 1 or 2	Postoperative complications No significant difference in tooth mobility was observed after Intervention 1 and 2 at 6, 12, and 24 mo after treatment
Postoperative pain and number of analgesic tablets	Postoperative pain Discomfort was reported by 2 patients treated with Intervention 1 (11.5 ± 0.7 VAS units) and by 4 patients treated with Intervention 2 (12.3 ± 3.1 VAS units) Number of analgesics After Intervention 1 and Intervention 2, 4 patients in each group needed rescue analgesics The average dose (number of tablets) was 0.3 ± 0.6 after Intervention 1 and 0.5 ± 0.1 after Intervention 2	Postoperative pain No significant difference in postoperative pain was found between Interventions	
Intraoperative pain and hardship of the procedure	Intraoperative pain No intraoperative pain was reported by patients receiving either Intervention 1 or Intervention 2 Hardship of the procedure None of the treated patients reported patients reported personal feeling of hardship of the procedure		
Intervention 2 (combination therapy) Flap design and regenerative technology	M-MIST+EMD+DBBM	Full-thickness buccal and palatal/lingual flaps + rhPDGF-BB + p-TCP	MPPT/SPPT+rhFGF-2+ DBBM
Intervention 1 (monotherapy) Flap design and regenerative technology	M-MIST+EMD	Full-thickness buccal and palatal/lingual flaps + β-TCP	MPPT/SPPT+rhFGF-2
First author (year)	Cortellini (2011)	Jayakumar (2011)	Aoki (2020)

15d and 12-mo postsurgery,

respectively)

	Intervention 1	Intervention 2					
	(monotherapy)	(combination therapy)					VIL
First author (year)	Flap design and regenerative technology	Flap design and regenerative technology	Intraoperative pain and hardship of the procedure	Postoperative pain and number of analgesic tablets	Postoperative complications	Chair time	Additional parameters
Lee (2020)	Full-thickness flap+DBBM	Full-thickness flap + EMD + DBBM		Postoperative pain Significantly greater postoperative pain level was recorded after Intervention 1 compared with Intervention 2 Pain duration was significantly longer after Intervention 1 compared with Intervention 2	Postoperative complications No significant differences in swelling severity and duration were observed between Interventions No significant differences in the prevalence of postoperatory spontaneous bleeding, ulcerations, and wound dehiscence were observed between Interventions	Intervention 2 was Intervention 1 onger than Intervention 1 (41.3 ± 9.9 vs 38.5 ± 11.1 min, respectively) although differences did not reach statistical significance	Enduditiology 2000
Sánchez (2020)	CAF or papilla preservation techniques + XBS	CAF or papilla preservation techniques+XBS+ PDL-MSCs		Number of analgesics A higher number of analgesics was used after Intervention 2 (4.6±4.2) compared with Intervention 1 (2.4±3.2, although differences did not reach statistical significance Postoperative pain Mild/moderate postoperative pain was similarly reported after Intervention 1 or 2	Postoperative complications Intervention 1 and 2 resulted in similar postoperative swelling, dentine hypersensitivity and postoperative healing (as evaluated at 1, 2, 4, and 12 wk after surgery)		Satisfaction with aesthetic appearance Lower satisfaction was reported after Intervention 2 (7.38 ± 2.9 VAS units) compared with Intervention 1 (8.80 ± 2.82 VAS units), although the difference did not reach statistical significance Evaluation of the patient well-being and oral health related quality of life. No significant differences in patient well-being and quality of life were reported after Intervention 1 (OHIP-14: 4.2±2.9 and 2.7±3.4, as evaluated 15 days and 12-months post-surgery, respectively) and Intervention 2 (OHIP-14:5.7±3.1 and 7.0±10.73, as evaluated 15 days and 12-months post-surgery, respectively)

enamel matrix derivative (Emdogain); e-PTFE, expanded polytetrafluoroethylene; M-MIST, modified minimally invasive surgical technique⁴²; MPPT, modified papilla preservation technique⁵⁴; OHIP-14: Abbreviations: β -TCP, beta-tricalcium phosphate; CAF, coronally advanced flap technique (Zucchelli and De Sanctis, 2008); DBBM, deproteinized bovine bone mineral; EHI, Early Healing Index⁵⁶; EMD, Oral Health Impact Profile; OHRQL-J, Oral Health-Related Quality of Life - Japan; PDL-MSCs, periodontal ligament-derived mesenchymal stem cells; rhFGF-2, recombinant human fibroblast growth factor-2; rhPDGF-BB, recombinant human platelet-derived growth factor-BB; SBC, synthetic bone graft substitute (mixture of 60% hydroxyapatite and of 40% of beta tricalcium phosphate); SPPT, simplified papilla preservation technique⁵⁵; VAS, visual analog scale; XBS, xenogeneic bone substitute.

Main findings of the only controlled study (split-mouth randomized controlled trial) evaluating the effect of a specific perioperative and postoperative protocol on the invasiveness of a periodontal regenerative procedure in the treatment of intraosseous defects TABLE 5

	Intervention 1	Intervention 2		Coc wilding on ovither on the
(year)	Flap design and regenerative technology	Flap design and regenerative technology	Postoperative pain and dose of analgesics	complications
Ozcelik et al (2008)	Full mucoperiostal buccal and lingual access flaps+EMD	Full mucoperiostal buccal and lingual access flaps + EMD + LLLT	Postoperative pain Significantly lower pain was reported in the first and second postoperative days by patients undergoing Intervention 2 compared with patients undergoing Intervention 1	Postoperative complications Significantly lower number of patients showing a pronounced gingival swelling was observed during the first postoperative week after Intervention 2 compared with Intervention 1

Abbreviations: EMD, enamel matrix derivative (Emdogain); LLLT, low-level laser therapy

Data consistently showed a longer surgery-related chair time for combined therapies compared with monotherapies. To what extent chair time was prolonged because of application of the combined therapy seemed to vary depending on the regenerative technology. In particular, the mean additional time to combine enamel matrix derivative to a scaffold biomaterial varied from 3⁴⁹ to 5 minutes, ⁴² while it amounted to an 8 extra minutes to place a membrane at a site treated with enamel matrix derivative. ³⁹ In all studies, however, the differences in surgery-related chair time between monotherapies and combined therapies did not reach statistical significance.

Quality of life and satisfaction with aesthetic appearance

Two recent studies evaluated the quality of life, as assessed according to the Oral Health Impact Profile Questionnaire - 14⁵⁰ and the Oral Health-Related Quality of Life tool, ⁵¹ in patients undergoing regenerative surgery with mono vs combined therapy. While one study did not find a significant impact of the regenerative strategy (recombinant human fibroblast growth factor-2 vs recombinant human fibroblast growth factor-2 plus deproteinized bovine bone mineral) on the quality of life, as evaluated at 6, 12, and 24 months after surgery, 51 in the other study, patients' well-being and quality of life at 15 days and 1 year after treatment were found to be superior following monotherapy (deproteinized bovine bone mineral) compared with combined therapy (periodontal ligament-derived mesenchymal stem cells plus deproteinized bovine bone mineral). 50

In the study by Sánchez et al,⁵⁰ patients receiving collagenated deproteinized bovine bone mineral with or without periodontal ligament-derived mesenchymal stem cells were asked to rate on a 10-mm visual analog scale their satisfaction with the aesthetic appearance of the surgical site at 12 months after surgery. No significant difference in patient satisfaction was recorded between mono and combined therapy. From an objective standpoint, a mean gingival recession increase of 1 mm was observed in both groups, without statistically significant intergroup differences.

Secondary outcomes

From a clinical standpoint, both mono and combined therapies resulted in significant improvements in the clinical parameters, with the majority of studies failing to find differences between the two types of therapies at a follow-up ranging from 6 to 24 months. Similar clinical efficacy in terms of clinical attachment gain and probing depth reduction were reported for the following comparisons: enamel matrix derivative vs enamel matrix derivative plus deproteinized bovine bone mineral 42,47; enamel matrix derivative vs enamel matrix derivative plus resorbable membrane³⁹; deproteinized bovine bone mineral vs deproteinized bovine bone mineral plus enamel matrix derivative⁴⁹; deproteinized bovine bone mineral vs deproteinized bovine bone mineral plus periodontal ligament-derived mesenchymal stem cells⁵⁰; and recombinant human fibroblast growth factor-2 vs recombinant human fibroblast growth factor-2 plus deproteinized bovine bone mineral.⁵¹ Differently, one study reported significantly higher clinical attachment gain and probing depth reduction after treatment with combined therapy (beta-tricalcium phosphate plus recombinant

16000757, 2023, 1, Downloaded from https://onlinelibrary.wiley.com/doi/10.1111/prd.12467 by CochraneItalia, Wiley Online Library on [01/06/2023]. See the Terms and Conditions

and-conditions) on Wiley Online Library for rules of use; OA articles are governed by the applicable Creative Commons License

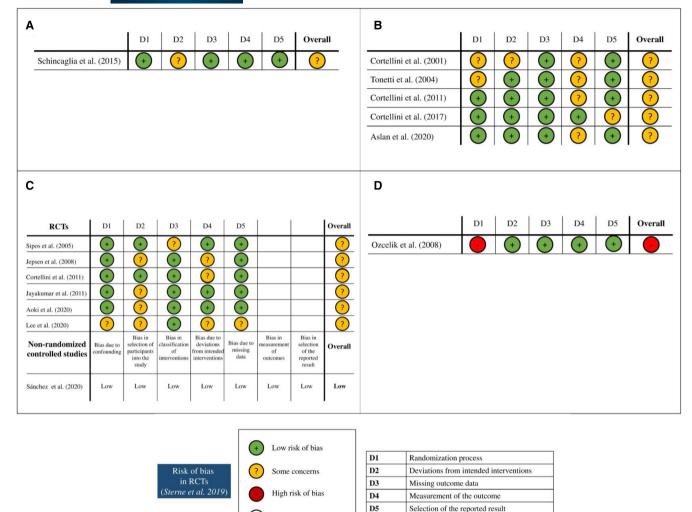

FIGURE 4 Risk of bias summary of studies evaluating the invasiveness of: A, Different access flap designs; B, Periodontal regenerative treatments vs open flap debridement; C, Monotherapies vs combined regenerative therapies; and D, Different perioperative and postoperative protocols. RCTs, randomized controlled trials

Outcome not collected

human platelet-derived growth factor-BB) compared with monotherapy (beta-tricalcium phosphate) at 3 and 6 months after treatment.⁴⁸

2.7.3 | May specific perioperative or postoperative protocols reduce the invasiveness of the intervention?

One randomized controlled trial evaluating the adjunctive effect of a low-level laser biostimulation at intraosseous defects treated with enamel matrix derivative contributed this section. ²⁶ The main study characteristics and findings are reported in Table 5. Biostimulation was performed with a diode laser with a wavelength of 588 nm and with an overall energy density per irradiation in 5 minutes of 4 J/cm². Overall, laser biostimulation was administered in sessions of 10 minutes each (5 minutes on the buccal aspect and 5 minutes on the lingual/palatal aspect) during surgery (after defect debridement), at the completion of the surgical treatment, and each postoperative day up to 5 days postsurgery.

The adjunctive use of low-level laser bio stimulation resulted in lower pain values (as reported on a 100-mm visual analog scale) during the entire postoperative period (from the first to the seventh day after surgery), with the difference between treatment groups reaching statistical significance at day 1 and day 2 following surgery.

This finding was paralleled by a significantly lower swelling in the first postoperatory week in patients who underwent biostimulation compared with controls.

Satisfaction with aesthetic appearance was not evaluated through questionnaires, but data on gingival recession increase were available from the study.

Secondary outcomes

The adjunctive use of biostimulation on enamel matrix derivativebased treatment resulted in a significantly lower increase in interproximal gingival recession at 6 and 12 months after surgery. Also, significant probing depth reduction and clinical attachment gain were observed at the 6- and 12-month follow-up in both groups, without significant intergroup differences.

2.8 Risk of bias

The risk of bias in the included studies is illustrated in Figure 4.

The only randomized controlled trial evaluating the effect of flap design on the invasiveness of a periodontal regenerative procedure²¹ was classified as "some concerns" (Figure 4A).

All randomized controlled trials comparing the invasiveness of periodontal regenerative treatments and open flap debridement 42-46 were classified as "some concerns" (Figure 4B).

The risk of bias, as evaluated in studies comparing mono and combined therapies in terms of invasiveness, is illustrated in Figure 4C. Six out of seven studies^{39,42,47-49,51} were classified as "some concerns", while one quasi-randomized study⁵⁰ was at low risk of bias.

Figure 4D shows the risk of bias of the single study evaluating the effect of a specific perioperative and postoperative protocol based on low-level laser therapy on invasiveness.²⁶ The study was judged to be at a high risk of bias.

CONCLUDING REMARKS

The present systematic review focused on aspects (related to either the surgical procedure per se or to perioperative and postoperative adjunctive treatments) that may reduce the invasiveness of the intervention. A systematic literature search was performed for controlled clinical trials, and 13 articles were included. Although pertinent scientific evidence could be retrieved for each focused question of the review, it must be considered that two out of the three focused questions (1 and 3) were supported by evidence from a single study, and the risk of bias was classified as "some concerns" for the majority of included studies.

Based on the results of one randomized controlled trial²¹ showing "some concerns" when evaluated for risk of bias, the selection of flap design was demonstrated to impact significantly on the invasiveness of the regenerative procedure. In particular, by preferring the Single Flap Approach 17,18 to the Double Flap Approach based on papilla preservation techniques, 54,55 better quality of early wound healing and a more tolerable postoperative course (in terms of postoperative pain and need for analgesics) can be obtained when performing a regenerative surgery with a bioactive agent and a graft material. Also, the Single Flap Approach allows for maintaining (if not improving, as suggested by a nonsignificant tendency to greater clinical attachment gain and probing depth reduction compared with the Double Flap Approach) a high reconstructive performance of the procedure. 21 This observation is confirmed by recent systematic reviews, where the Single Flap Approach was associated with 1 and 0.93 mm greater clinical attachment gain and probing depth reduction, respectively, compared with the Double Flap Approach, 28 or was characterized by

the best clinical performance among flap designs used within an enamel matrix derivative-based regenerative procedure. 30

Overall, data from the present review seem to indicate that, whenever appropriate, the Single Flap Approach or its variants 17-19,58 should be considered as the flap of choice to perform a minimally invasive periodontal regenerative procedure. The use of the Double Flap Approach should be restricted to cases where defect anatomy prevents the possibility of performing adequate root and defect instrumentation through access created on only one aspect (buccal or lingual/palatal).⁵⁹ Among patients undergoing the Single Flap Approach in the study by Schincaglia et al,²¹ none was excluded due to insufficient surgical access or a defect extension preventing adequate root and defect instrumentation, thus indicating that Single Flap Approach is applicable in the vast majority of cases. This consideration is further confirmed by epidemiological studies on the morphology of intraosseous defects that suggest that a single surgical access may represent a suitable option in a substantial proportion of vertical osseous defects. 60,61

Recent systematic reviews showed that combination therapies (ie, guided tissue regeneration+graft or enamel matrix derivative+graft) are generally superior (in terms of clinical attachment gain and residual probing depth) to either monotherapies or open flap debridement.^{3,12} Combination therapies are currently considered the strategy of choice when treating (a) defects with unfavorable morphology (ie, characterized by a dominant one-wall component and wide defect angle), where the space-making effect of membranes and graft may limit flap collapse and enhance the stability of the blood clot^{3,40}; and (b) defects located in aesthetically sensitive areas, where they have been shown to mitigate the interproximal gingival recession increase compared with monotherapies or open flap debridement. 62-64 Within the present systematic review, it was evaluated if and in which clinical scenarios the simplification of the regenerative strategy (through the selection of a monotherapy or open flap debridement) may favorably impact on invasiveness while maintaining a high clinical performance of the intervention. Based on findings from the included studies (all classified as "some concerns" when evaluated for risk of bias), the impact varies according to the regenerative technology that is considered, favoring monotherapies in some cases but combination therapies under other conditions. In particular: (a) when treating a three-wall intraosseous defect with enamel matrix derivative, the additional use of a nonresorbable expanded polytetrafluoroethylene membrane significantly increases the invasiveness of the intervention in terms of pain, complications, and surgery-related chair time. Moreover, its use is not justified by an enhancement of clinical outcomes³⁹; (b) the application of enamel matrix derivative at one-wall intraosseous defects receiving deproteinized bovine bone mineral may limit postoperative pain intensity and duration, ⁴⁹ probably because of the anti-inflammatory effect of enamel matrix derivative²³; (c) the additional use of a nonautogenous (synthetic or xenogeneic) graft material at defects with varying morphology receiving either a bioactive agent (enamel matrix derivative, recombinant human platelet-derived growth factor-BB, recombinant

human fibroblast growth factor-2) or periodontal ligament-derived mesenchymal stem cells does not affect the invasiveness of the intervention while resulting in an improvement of the clinical performance 42,47,48,50,51; and (d) when performed through the elevation of a single flap, open flap debridement may represent a valid option to reduce surgery-related chair time and costs compared with regenerative treatment based on enamel matrix derivative with or without deproteinized bovine bone mineral, while maintaining similar clinical outcomes. 42,46

Data from a single randomized controlled trial at high risk of bias suggest that the invasiveness of a periodontal regenerative procedure can be favorably modulated through the perioperative and postoperative application of low-level laser biostimulation. ²⁶ It must be considered, however, that the application of low-level laser therapy is associated with additional costs and a longer chair time for its administration during surgery and additional recall visits. Moreover, the adjunctive clinical benefit of low-level laser biostimulation in periodontal therapy is still a matter of debate. ^{25,26,65,66} Overall, these results should be interpreted with caution, and call for further studies evaluating the potential of such technology in periodontal regenerative surgery.

4 | RECOMMENDATIONS FOR PRACTICE

According to the results of the present systematic review, the following recommendations can be given to the clinician who is willing to perform a regenerative treatment of periodontal intraosseous defects according to a minimally invasive approach:

- The selection of a flap design based on the elevation of a single (buccal or lingual) flap positively influences the intensity of postoperative pain and improves the quality of early wound healing compared with double flaps based on papilla preservation techniques.
- 2. The impact of the regenerative technology on invasiveness depends on the type of device: while the adjunctive use of a membrane is associated with significantly longer surgery-related chair time and higher postoperative pain, the adjunctive use of enamel matrix derivative or a graft material improved or did not influence, respectively, the invasiveness of the intervention.
- 3. Compared with regenerative treatment, open flap debridement performed through the elevation of a single access flap may represent a valid option to reduce surgery-related chair time and costs. However, a histological evaluation of the nature of the reconstructed tissues at defect sites undergoing open flap debridement with single flap access is still lacking, and the presurgery conditions (eg, probing depth, defect severity, defect morphology), which may benefit from this type of approach in terms of invasiveness, have not yet been defined;
- Intraoperative and postoperative low-level laser biostimulation of the defect site may favorably modulate the postoperative course.

DATA AVAILABILITY STATEMENT

The data that support the findings of this study are available from the corresponding author upon reasonable request.

ACKNOWLEDGMENT

Open Access Funding provided by Universita degli Studi di Ferrara within the CRUI-CARE Agreement.

ORCID

Anna Simonelli https://orcid.org/0000-0003-2332-7332

REFERENCES

- Sanz M, Herrera D, Kebschull M, et al. EFP workshop participants and methodological consultants. Treatment of stage I-III periodontitis-the EFP S3 level clinical practice guideline. J Clin Periodontol. 2020:47:4-60.
- 2. Graziani F, Gennai S, Cei S, et al. Clinical performance of access flap surgery in the treatment of the intrabony defect. A systematic review and meta-analysis of randomized clinical trials. *J Clin Periodontol.* 2012:39:145-156.
- Nibali L, Koidou VP, Nieri M, Barbato L, Pagliaro U, Cairo F. Regenerative surgery versus access flap for the treatment of intrabony periodontal defects: a systematic review and meta-analysis. J Clin Periodontol. 2020;47:320-351.
- Listgarten MA, Rosenberg MM. Histological study of repair following new attachment procedures in human periodontal lesions. J Periodontol. 1979;50:333-344.
- Bowers GM, Chadroff B, Carnevale R, et al. Histologic evaluation of new attachment apparatus formation in humans. Part I. J Periodontol. 1989;60:664-674.
- Hiatt WH, Schallhorn RG, Aaronian AJ. The induction of new bone and cementum formation. IV. Microscopic examination of the periodontium following human bone and marrow allograft, autograft and non-grafted periodontal regenerative procedures. J Periodontol. 1978;49:495-512.
- Dragoo MR, Sullivan HC. A clinical and histological evaluation of autogenous iliac bone grafts in humans. I. Wound healing 2 to 8 months. J Periodontol. 1973;45:599-613.
- Camelo M, Nevins M, Schenk R, et al. Clinical, radiographic, and histologic evaluation of human periodontal defects treated with bio-Oss® and bio-Gide. Int J Periodont Rest Dent. 1998;18:321-331.
- Sculean A, Windisch P, Keglevich T, et al. Clinical and histologic evaluation of human intrabony defects treated with an enamel matrix protein derivative combined with a bovine-derived xenograft. Int J Periodont Rest Dent. 2003;23:47-55.
- Bosshardt DD, Sculean A, Windisch P, Pjetursson BE, Lang NP. Effects of enamel matrix proteins on tissue formation along the roots of human teeth. J Periodontal Res. 2005;40:158-167.
- Trombelli L, Heitz-Mayfield LJ, Needleman I, et al. A systematic review of graft materials and biological agents for periodontal intraosseous defects. J Clin Periodontol. 2002;29:117-135.
- Stavropoulos A, Bertl K, Spineli LM, Sculean A, Cortellini P, Tonetti M. Medium- and long-term clinical benefits of periodontal regenerative/reconstructive procedures in intrabony defects: systematic review and network meta-analysis of randomized controlled clinical studies. J Clin Periodontol. 2021;48:410-430.
- Trombelli L, Farina R. Clinical outcomes with bioactive agents alone or in combination with grafting or guided tissue regeneration. J Clin Periodontol. 2008;35:117-135.
- 14. Wikesjö UM, Nilvéus RE, Selvig KA. Significance of early healing events on periodontal repair: a review. *J Periodontol*. 1992;63:158-165.

- 16. Azuma H, Kono T, Morita H, et al. Single flap periodontal surgery induces early fibrous tissue generation by wound stabilization. *J Hard Tissue Biol.* 2017;26:119-126.
- Trombelli L, Farina R, Franceschetti G. Use of the single flap approach in periodontal reconstructive surgery. Dent Cadmos. 2007:8:15-25. (article in Italian).
- Trombelli L, Farina R, Franceschetti G, Calura G. Single-flap approach with buccal access in periodontal reconstructive procedures. J Periodontol. 2009;80:353-360.
- Cortellini P, Tonetti MS. Improved wound stability with a modified minimally invasive surgical technique in the regenerative treatment of isolated interdental intrabony defects. J Clin Periodontol. 2009;36:157-163.
- Trombelli L, Simonelli A, Schincaglia GP, Cucchi A, Farina R. Single-flap approach for surgical debridement of deep intraosseous defects: a randomized controlled trial. *J Periodontol*. 2012:83:27-35.
- Schincaglia GP, Hebert E, Farina R, Simonelli A, Trombelli L. Single versus double flap approach in periodontal regenerative treatment. J Clin Periodontol. 2015;42:557-566.
- Zucchelli G, Bernardi F, Montebugnoli L, De SM. Enamel matrix proteins and guided tissue regeneration with titanium-reinforced expanded polytetrafluoroethylene membranes in the treatment of infrabony defects: a comparative controlled clinical trial. J Periodontol. 2002;73:3-12.
- Miron RJ, Sculean A, Cochran DL, et al. Twenty years of enamel matrix derivative: the past, the present and the future. J Clin Periodontol. 2016;43:668-683.
- Hemaid S, Saafan A, Hosny M, et al. Enhancement of healing of periodontal Intrabony defects using 810 nm diode laser and different advanced treatment modalities: a blind experimental study. Open Access Maced J Med Sci. 2019;7(11):1847-1853.
- Doğan GE, Demir T, Orbak R. Effect of low-level laser on guided tissue regeneration performed with equine bone and membrane in the treatment of intrabony defects: a clinical study. *Photomed Laser* Surg. 2014;32:226-231.
- Ozcelik O, Cenk Haytac M, Seydaoglu G. Enamel matrix derivative and low-level laser therapy in the treatment of intra-bony defects: a randomized placebo-controlled clinical trial. J Clin Periodontol. 2008;35:147-156.
- 27. Nibali L, Buti J, Barbato L, Cairo F, Graziani F, Jepsen S. Adjunctive effect of systemic antibiotics in regenerative/reconstructive periodontal surgery a systematic review with meta-analysis. *Antibiotics (Basel)*. 2021;11(1):8.
- Clementini M, Ambrosi A, Cicciarelli V, de Risi V, Sanctis M. Clinical performance of minimally invasive periodontal surgery in the treatment of infrabony defects: systematic review and meta-analysis. J Clin Periodontol. 2019;46:1236-1253.
- Barbato L, Selvaggi F, Kalemaj Z, et al. Clinical efficacy of minimally invasive surgical (MIS) and non-surgical (MINST) treatments of periodontal intra-bony defect. A systematic review and network meta-analysis of RCT's. Clin Oral Investig. 2020;24: 1125-1135
- Trombelli L, Simonelli A, Quaranta A, et al. Effect of flap design for enamel matrix derivative application in intraosseous defects. JDR Clin Trans Res. 2021;6:184-194.
- 31. Koop R, Merheb J, Quirynen M. Periodontal regeneration with enamel matrix derivative in reconstructive periodontal therapy: a systematic review. *J Periodontol*. 2012;83:707-720.
- Kao RT, Nares S, Reynolds MA. Periodontal regeneration intrabony defects: a systematic review from the AAP regeneration workshop. J Periodontol. 2015;86:77-104.

- Aslan S, Buduneli N, Cortellini P. Entire papilla preservation technique: a novel surgical approach for regenerative treatment of deep and wide intrabony defects. *Int J Periodontics Restorative Dent*. 2017;37:227-233.
- Teparat T, Solt CW, Claman LJ, Beck FM. Clinical comparison of bioabsorbable barriers with non-resorbable barriers in guided tissue regeneration in the treatment of human intrabony defects. J Periodontol. 1998:69:632-641.
- Stein JM, Fickl S, Yekta SS, Hoischen U, Ocklenburg C, Smeets R. Clinical evaluation of a biphasic calcium composite grafting material in the treatment of human periodontal intrabony defects: a 12-month randomized controlled clinical trial. *J Periodontol*. 2009:80:1774-1782.
- 36. Reynolds MA, Kao RT, Camargo PM, et al. Periodontal regeneration intrabony defects: a consensus report from the AAP regeneration workshop. *J Periodontol.* 2015;86:105-107.
- Esposito M, Grusovin MG, Coulthard P, et al. Enamel matrix derivative (Emdogain) for periodontal tissue regeneration in intrabony defects. Cochrane Database Syst Rev. 2005;19(4):CD003875.
- Sculean A, Windisch P, Chiantella GC, Donos N, Brecx M, Reich E. Treatment of intrabony defects with enamel matrix proteins and guided tissue regeneration. A prospective controlled clinical study. J Clin Periodontol. 2001;28(5):397-403.
- Sipos PM, Loos BG, Abbas F, Timmerman MF, van der Velden U.
 The combined use of enamel matrix proteins and a tetracycline-coated expanded polytetrafluoroethylene barrier membrane in the treatment of intra-osseous defects. J Clin Periodontol. 2005;32:765-772.
- Farina R, Simonelli A, Minenna L, Rasperini G, Trombelli L. Singleflap approach in combination with enamel matrix derivative in the treatment of periodontal intraosseous defects. Int J Periodontics Restorative Dent. 2014;34:497-506.
- 41. Trombelli L, Simonelli A, Pramstraller M, Wikesjö UME, Farina R. Single flap approach with and without guided tissue regeneration and a hydroxyapatite biomaterial in the management of intraosseous periodontal defects. *J Periodontol.* 2010;81:1256-1263.
- Cortellini P, Tonetti MS. Clinical and radiographic outcomes of the modified minimally invasive surgical technique with and without regenerative materials: a randomized-controlled trial in intra-bony defects. J Clin Periodontol. 2011;38:365-373.
- 43. Cortellini P, Tonetti MS, Lang NP, et al. The simplified papilla preservation flap in the regenerative treatment of deep intrabony defects: clinical outcomes and postoperative morbidity. *J Periodontol*. 2001;72:1702-1712.
- Tonetti MS, Fourmousis I, Suvan J, et al. Healing, post-operative morbidity and patient perception of outcomes following regenerative therapy of deep intrabony defects. J Clin Periodontol. 2004;31:1092-1098.
- 45. Cortellini P, Buti J, Pini Prato G, Tonetti MS. Periodontal regeneration compared with access flap surgery in human intra-bony defects 20-year follow-up of a randomized clinical trial: tooth retention, periodontitis recurrence and costs. *J Clin Periodontol*. 2017;44:58-66.
- Aslan S, Buduneli N, Cortellini P. Clinical outcomes of the entire papilla preservation technique with and without biomaterials in the treatment of isolated intrabony defects: a randomized controlled clinical trial. J Clin Periodontol. 2020;47:470-478.
- Jepsen S, Topoll H, Rengers H, et al. Clinical outcomes after treatment of intra-bony defects with an EMD/synthetic bone graft or EMD alone: a multicentre randomized-controlled clinical trial. J Clin Periodontol. 2008;35:420-428.
- 48. Jayakumar A, Rajababu P, Rohini S, et al. Multi-centre, randomized clinical trial on the efficacy and safety of recombinant human platelet-derived growth factor with β -tricalcium phosphate in human intra-osseous periodontal defects. *J Clin Periodontol.* 2011;38:163-172.

- 49. Lee JH, Kim DH, Jeong SN. Adjunctive use of enamel matrix derivatives to porcine-derived xenograft for the treatment of one-wall intrabony defects: two-year longitudinal results of a randomized controlled clinical trial. J Periodontol. 2020;91:880-889.
- Sánchez N, Fierravanti L, Núñez J, et al. Periodontal regeneration using a xenogeneic bone substitute seeded with autologous periodontal ligament-derived mesenchymal stem cells: a 12-month quasi-randomized controlled pilot clinical trial. J Clin Periodontol. 2020:47:1391-1402.
- Aoki H. Bizeniima T. Seshima F. et al. Periodontal surgery using rh-FGF-2 with deproteinized bovine bone mineral or rhFGF-2 alone: 2-year follow-up of a randomized controlled trial. J Clin Periodontol. 2021:48:91-99.
- Sterne JAC, Savović J, Page MJ, et al. RoB 2: a revised tool for assessing risk of bias in randomised trials. BMJ. 2019;366:14898.
- 53. Sterne JAC, Hernán MA, Reeves BC, et al. ROBINS-I: a tool for assessing risk of bias in non-randomised studies of interventions. BMJ, 2016:355:i4919.
- 54. Cortellini P, Prato GP, Tonetti MS. The modified papilla preservation technique: a new surgical approach for interproximal regenerative procedures. J Periodontol. 1995;66:261-266.
- Cortellini P, Prato GP, Tonetti MS. The simplified papilla preservation flap: a novel surgical approach for the management of soft tissues in regenerative procedures. Int J Periodontics Restorative Dent. 1999;19:589-599.
- Wachtel H, Schenk G, Böhm S, Weng D, Zuhr O, Hürzeler MB. 56. Microsurgical access flap and enamel matrix derivative for the treatment of periodontal intrabony defects: a controlled clinical study. J Clin Periodontol. 2003;30:496-504.
- Tonetti MS, Lang NP, Cortellini P, et al. Enamel matrix proteins in the regenerative therapy of deep intrabony defects. A multicentre randomized controlled clinical trial. J Clin Periodontol. 2002;29:317-325.
- Checchi L, Montevecchi M, Checchi V, et al. Coronally advanced single flap in periodontal reconstructive surgery. Dent Cadmos. 2008;76:46-58. (article in Italian).

- 59. Trombelli L, Simonelli A, Minenna L, Vecchiatini R, Farina R. Simplified procedures to treat periodontal intraosseous defects in esthetic areas. Periodontol 2000. 2018;77:93-110.
- 60. Vrotsos JA, Parashis AO, Theofanatos GD, Smulow JB. Prevalence and distribution of bone defects in moderate and advanced adult periodontitis. J Clin Periodontol. 1999:26:44-48.
- 61. Tal H. The prevalence and distribution of intrabony defects in dry mandibles. J Periodontol. 1984:55:149-154.
- 62. Zucchelli G. Amore C. Montebugnoli L. De Sanctis M. Enamel matrix proteins and bovine porous bone mineral in the treatment of intrabony defects: a comparative controlled clinical trial. J Periodontol. 2003:74:1725-1735.
- 63. Guida L, Annunziata M, Belardo S, Farina R, Scabbia A, Trombelli L. Effect of autogenous cortical bone particulate in conjunction with enamel matrix derivative in the treatment of periodontal intraosseous defects. J Periodontol. 2007;78:231-238.
- 64. Farina R, Simonelli A, Minenna L, et al. Change in the gingival margin profile after the single flap approach in periodontal intraosseous defects. J Periodontol. 2015;86:1038-1046.
- Attia MS, Hazzaa HH, Al-Aziz FA, et al. Evaluation of adjunctive use of low-level diode laser biostimulation with combined orthodontic regenerative therapy. J Int Acad Periodontol. 2019;21:63-73.
- Thalaimalai DBR, Victor DJ, Prakash PSG, Subramaniam S, Cholan PK. Effect of low-level laser therapy and platelet-rich fibrin on the treatment of intra-bony defects. J Lasers Med Sci. 2020;11: 456-463.

How to cite this article: Simonelli A, Severi M, Trombelli L, Farina R. Minimal invasiveness in the surgical treatment of intraosseous defects: A systematic review. Periodontol 2000.

2023;91:20-44. doi: 10.1111/prd.12467